1. **SINUS TACHYCARDIA – RATE = 115**



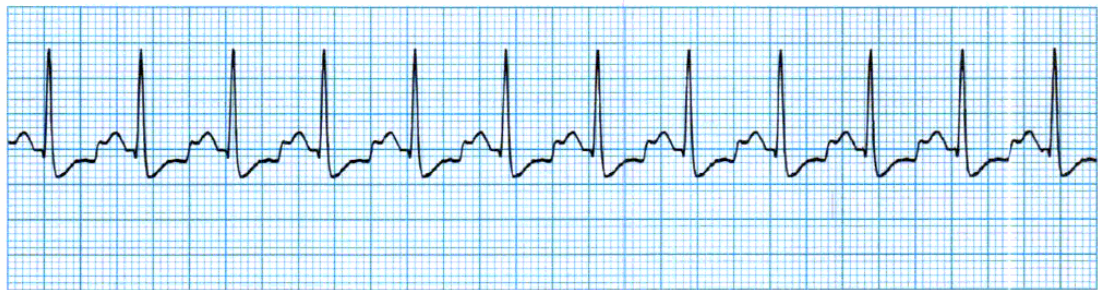

2. **60-CYCLE INTERFERENCE ARTIFACT**



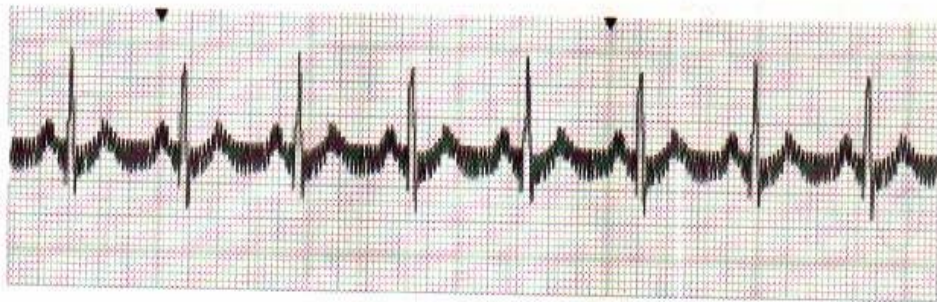

3. **FIRST-DEGREE AV BLOCK**



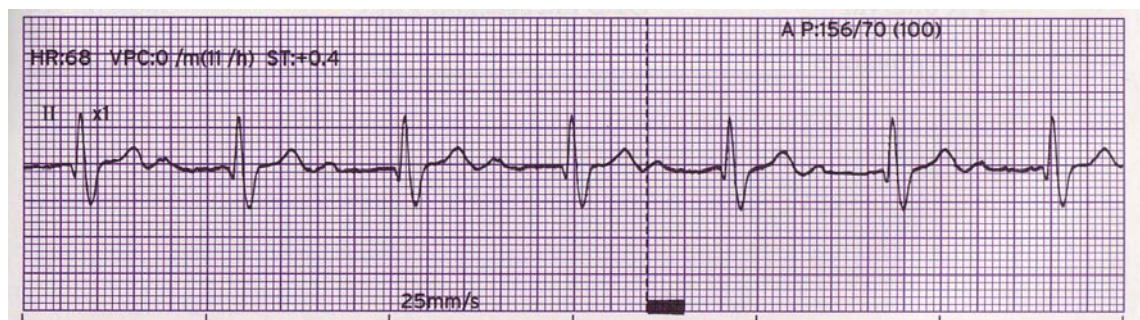

4. **ACCELERATED JUNCTIONAL ESCPE RHYTHM, RATE = 78**



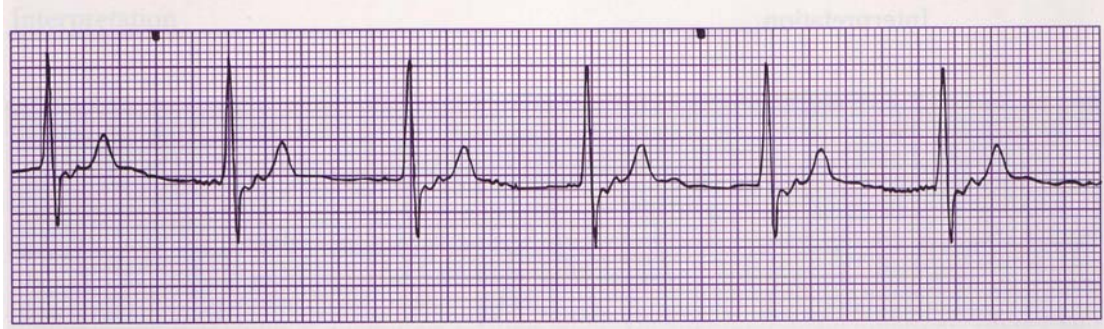

5. **VENTRICULAR TACHYCARDIA**

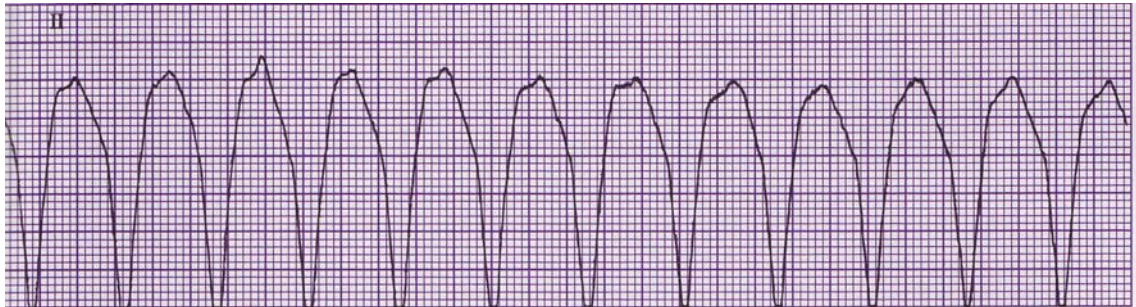

6. **NORMAL SINUS RHYTHM WITH ST DEPRESSION AND INVERTED T WAVE**

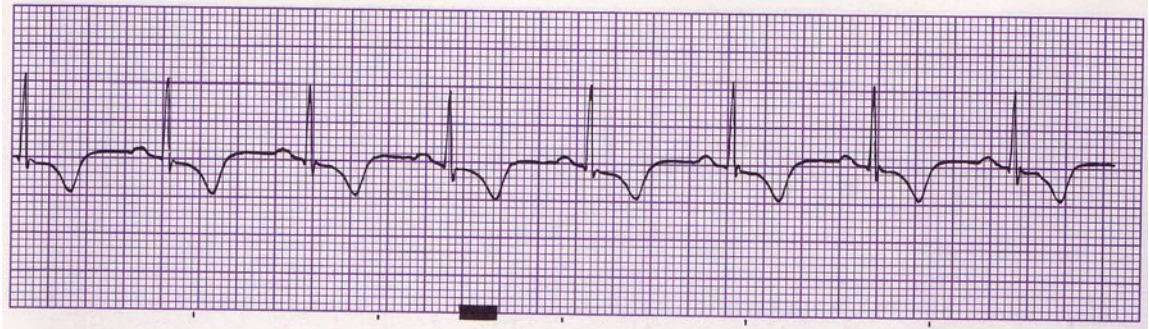

7. **ATRIAL FIBRILLATION**



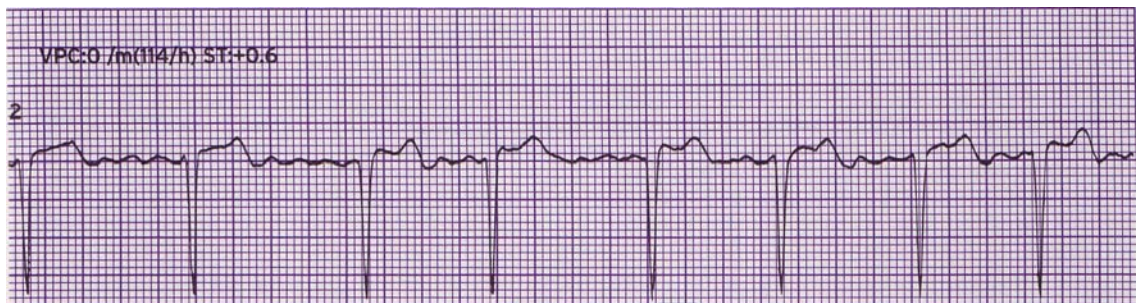

8. **COMPLETE HEART BLOCK**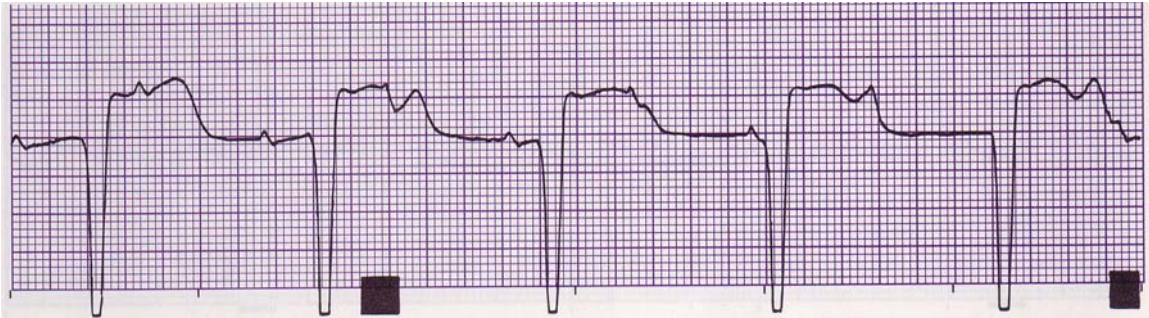 9. **2ND DEGREE AV BLOCK, TYPE I (WENCKEBACH)**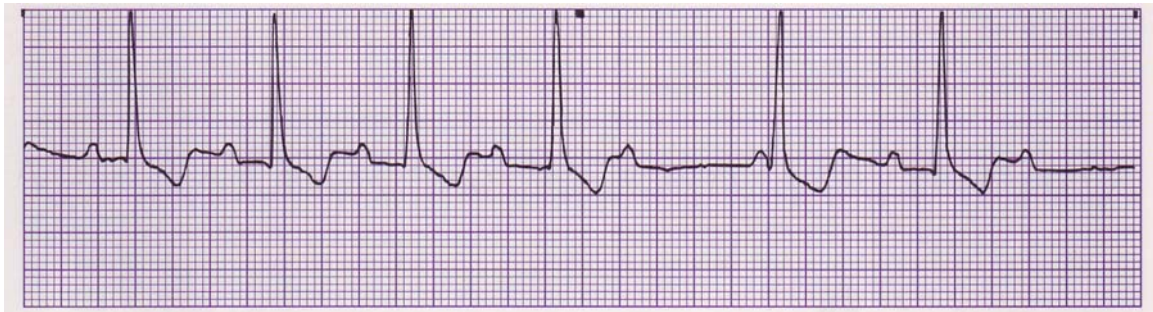 10. **ATRIAL FLUTTER**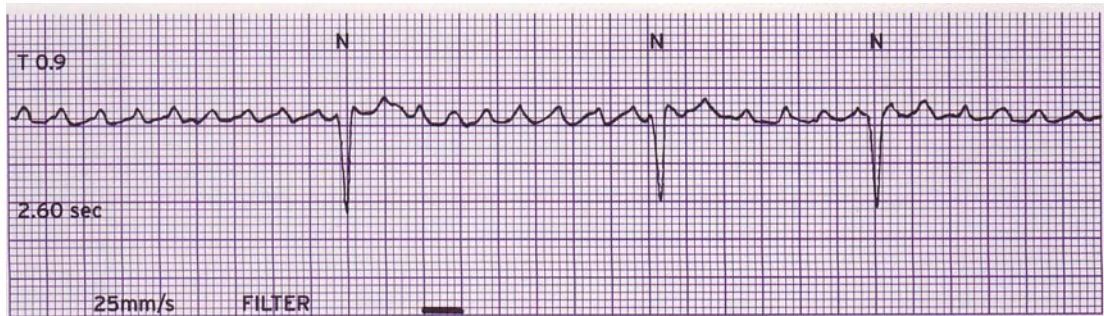 11. **ACCELERATED IDIOVENTRICULAR RHYTHM, RATE = 78**

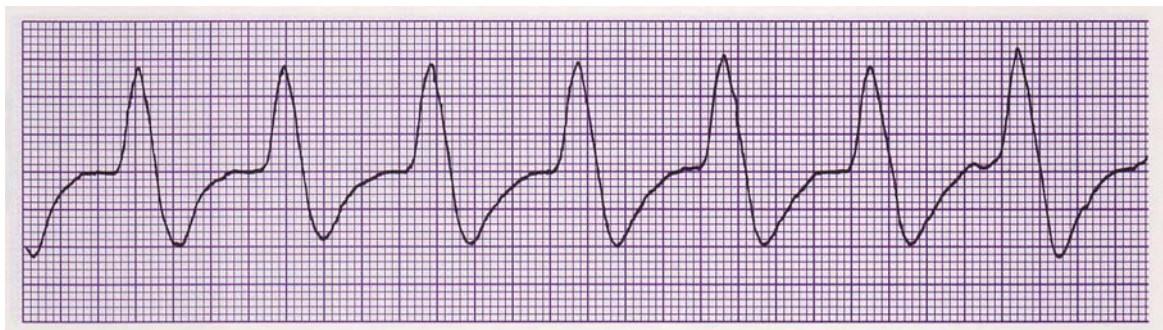

12. **ATRIAL FIBRILLATION, POORLY CONTROLLED**



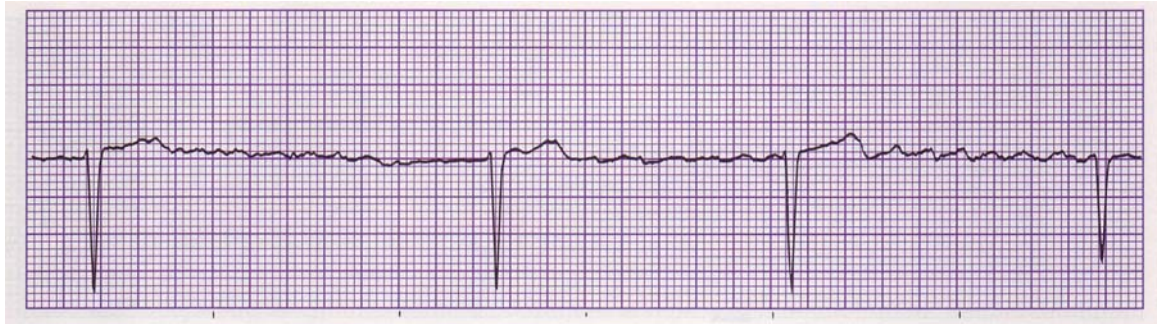

13. **2ND DEGREE HEART BLOCK, COULD BE EITHER TYPE I OR TYPE II**

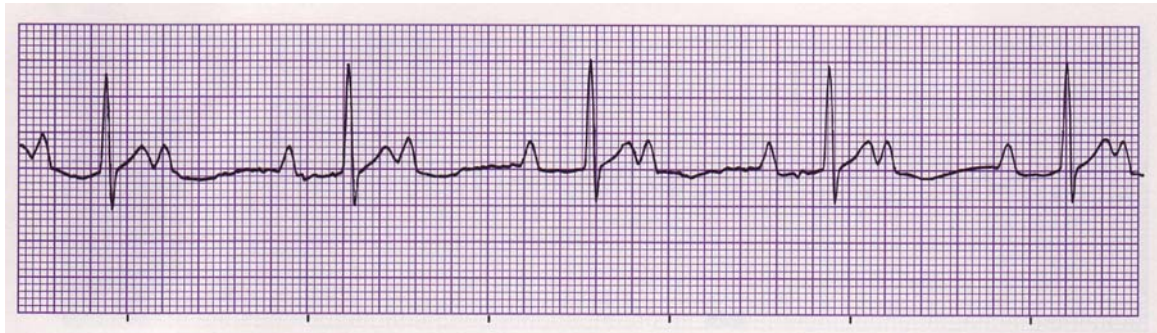

14. **1ST DEGREE HEART BLOCK**



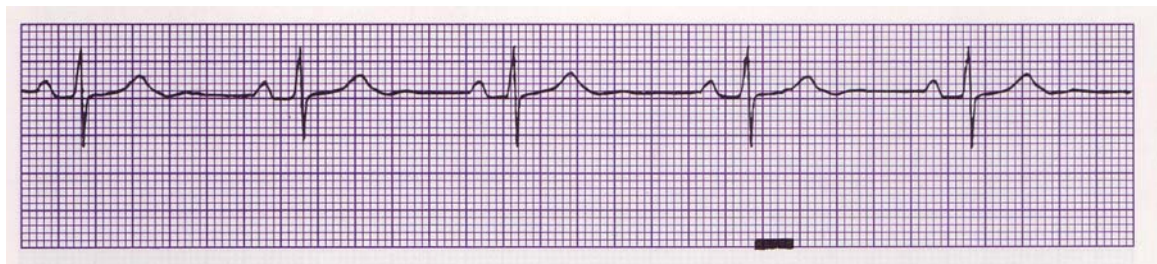

15. **FREQUENT UNIFOCAL PVCs**



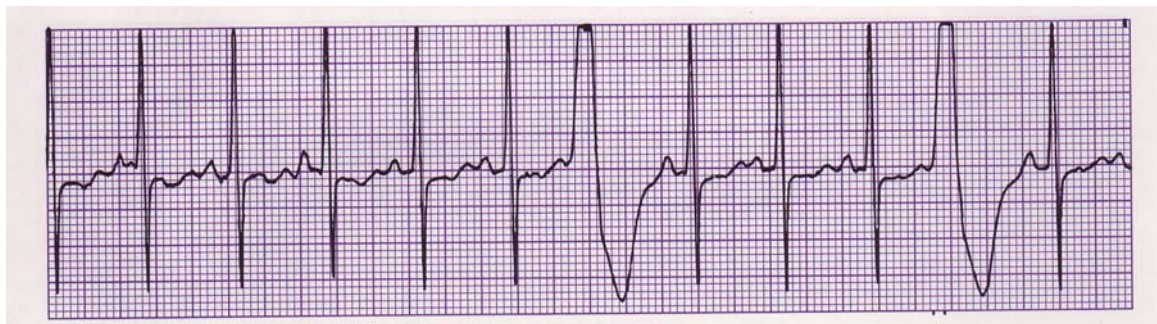

16. **ASYSTOLE**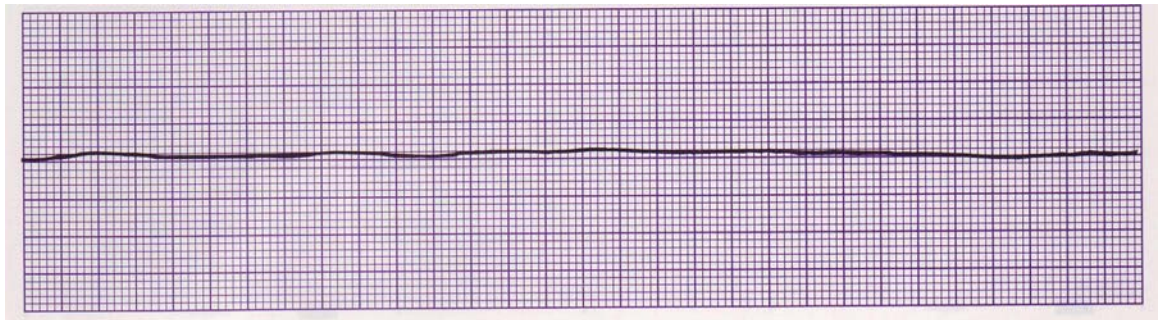 17. **VENTRICULAR FIBRILLATION**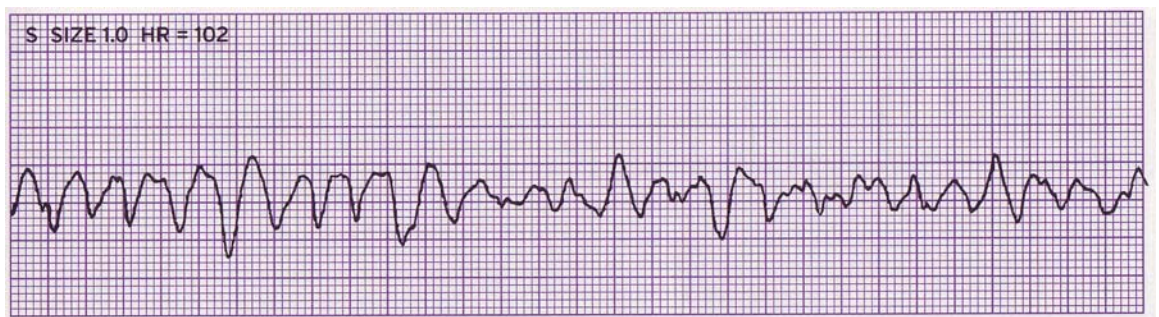 18. **NORMAL SINUS RHYTHM WITH VENTRICULAR TRIGEMINY**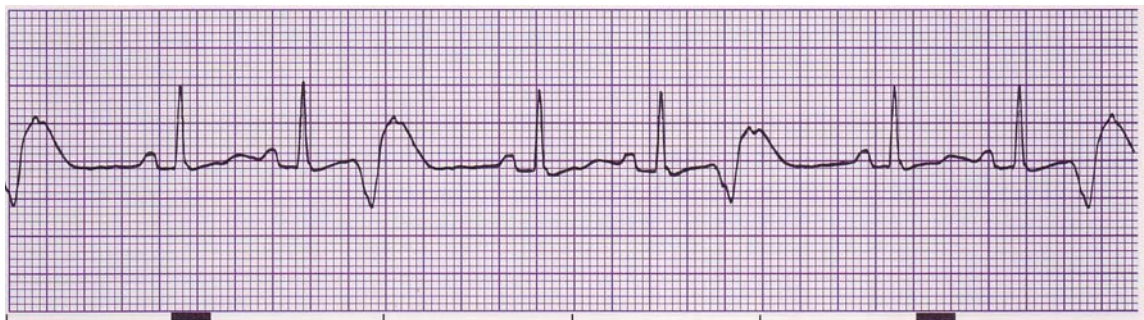 19. **IDIOVENTRICULAR ESCAPE RHYTHM**

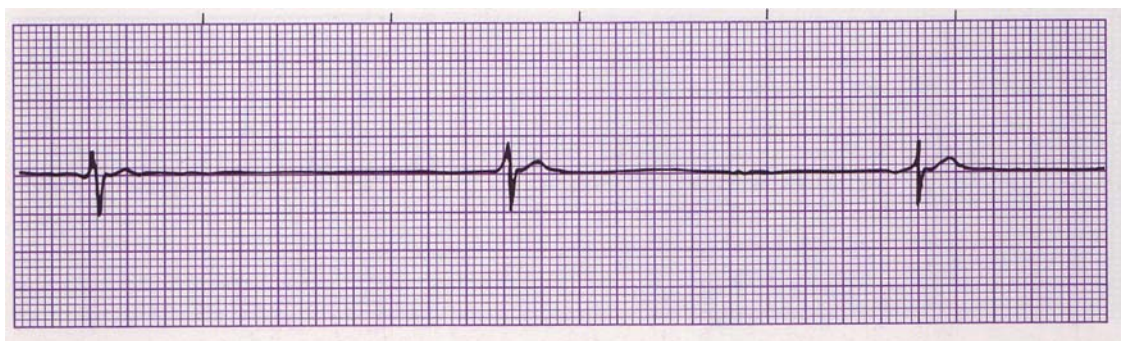

20. **SINUS TACHYCARDIA WITH UNIFOCAL PVC**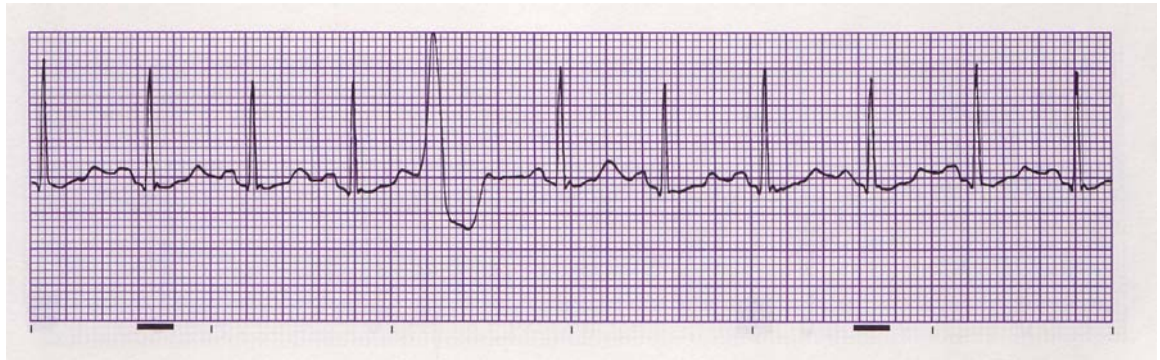 21. **NORMAL SINUS RHYTHM WITH MULTIFOCAL, COUPLET PVCs**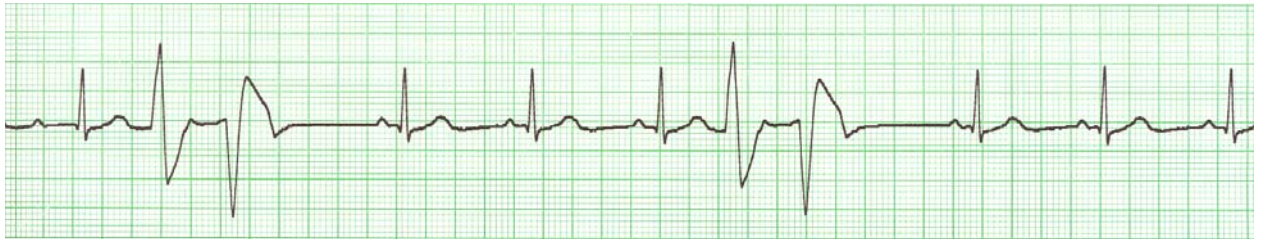 22. **NORMAL SINUS RHYTHM WITH FREQUENT PACs**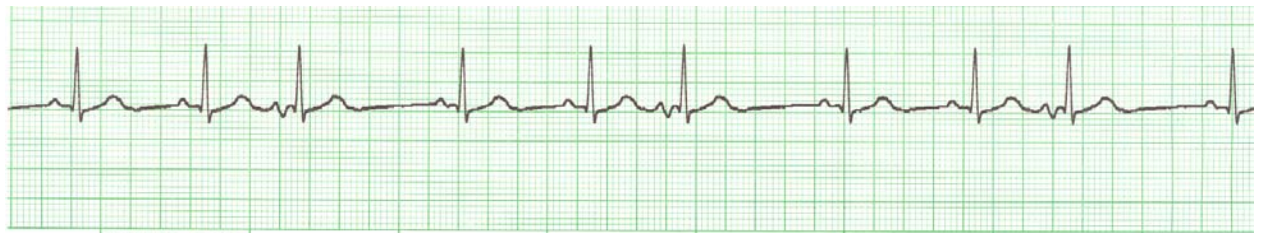 23. **NORMAL SINUS RHYTHM WITH ST DEPRESSION**

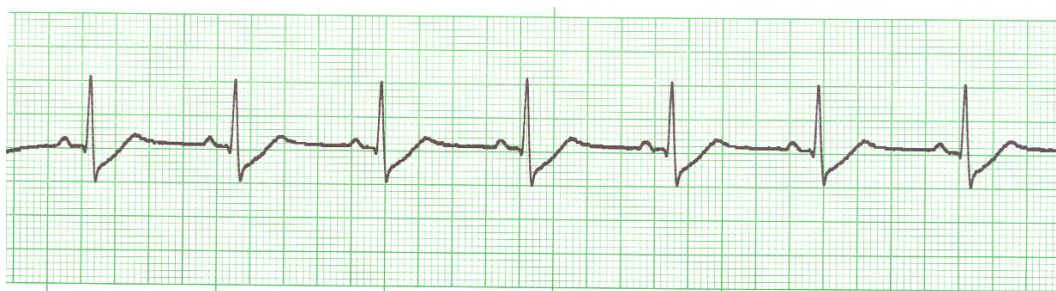

24. **NORMAL SINUS RHYTHM WITH VENTRICULAR BIGEMINY**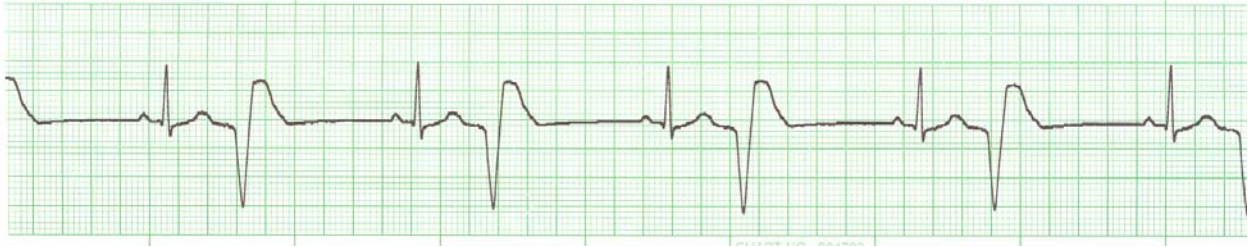 25. **NORMAL SINUS RHYTHM WITH RUN OF (SALVO) OF VENTRICULAR TACHYCARDIA**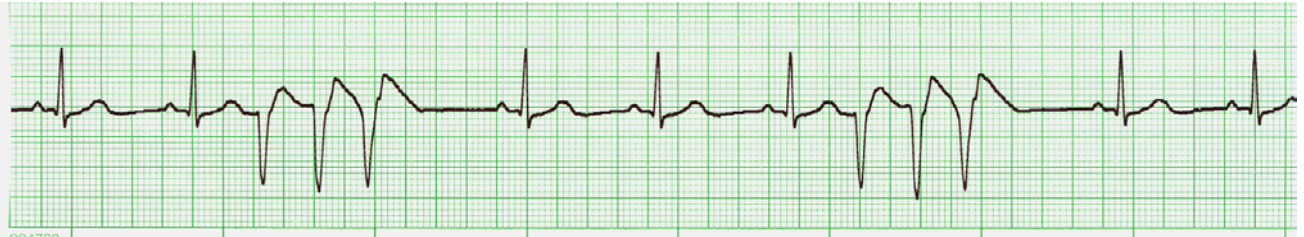 26. **BONUS (2 Points): TORSADES DE POINTES**